1/20

*FIG. 1*  
PRIOR ART



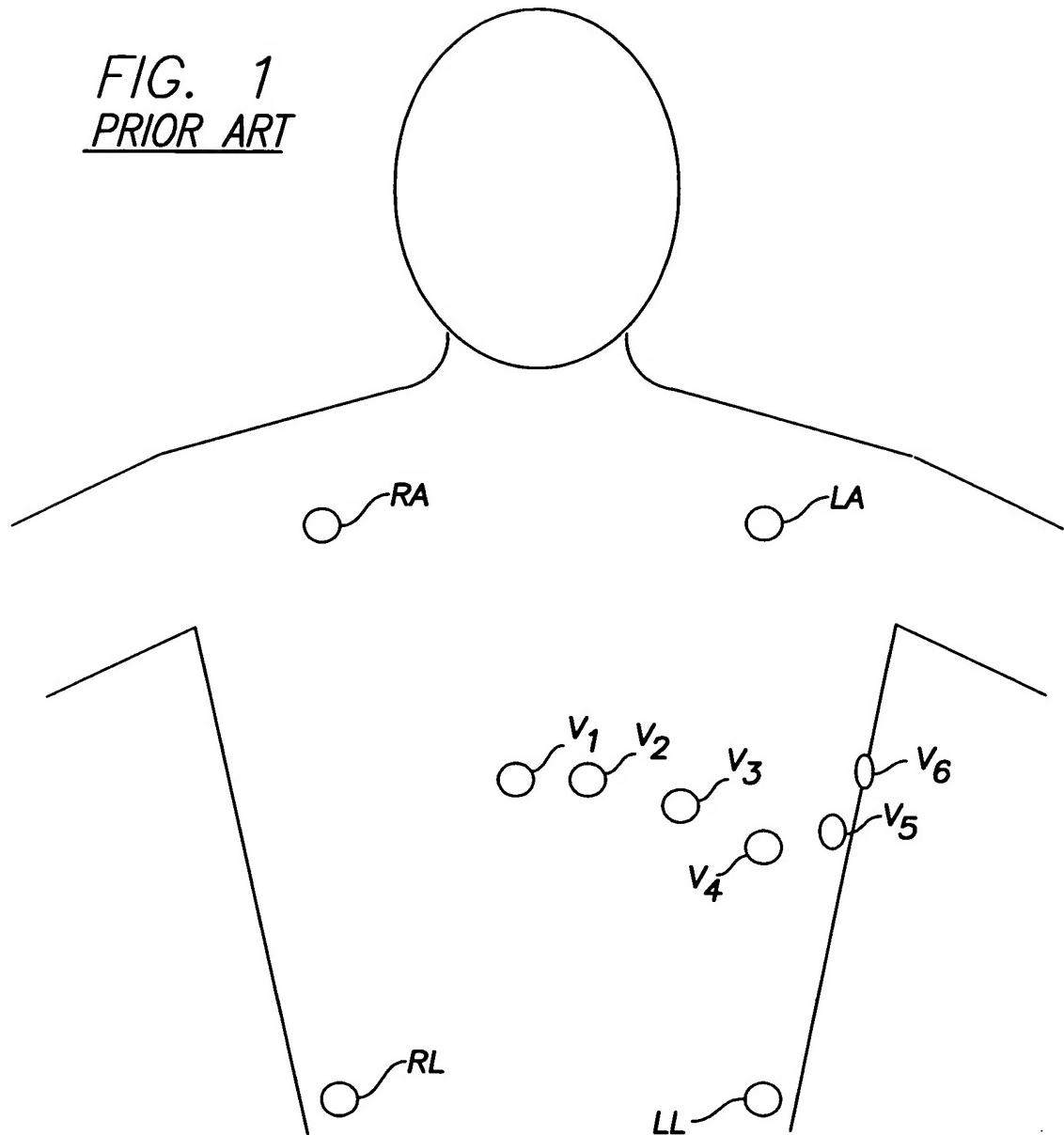

*FIG. 2*  
PRIOR ART

COMBINED SURFACE EKG



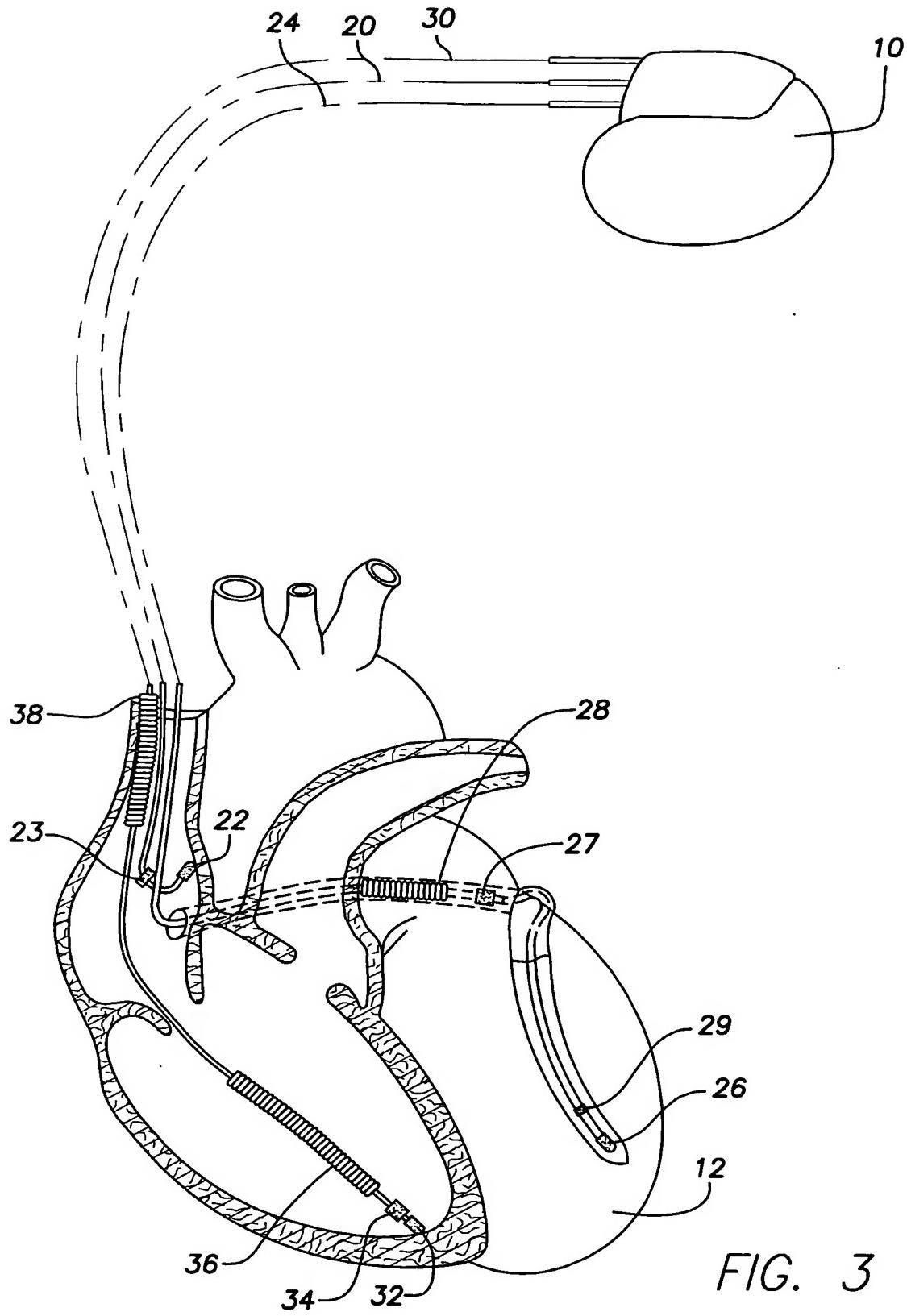

FIG. 3

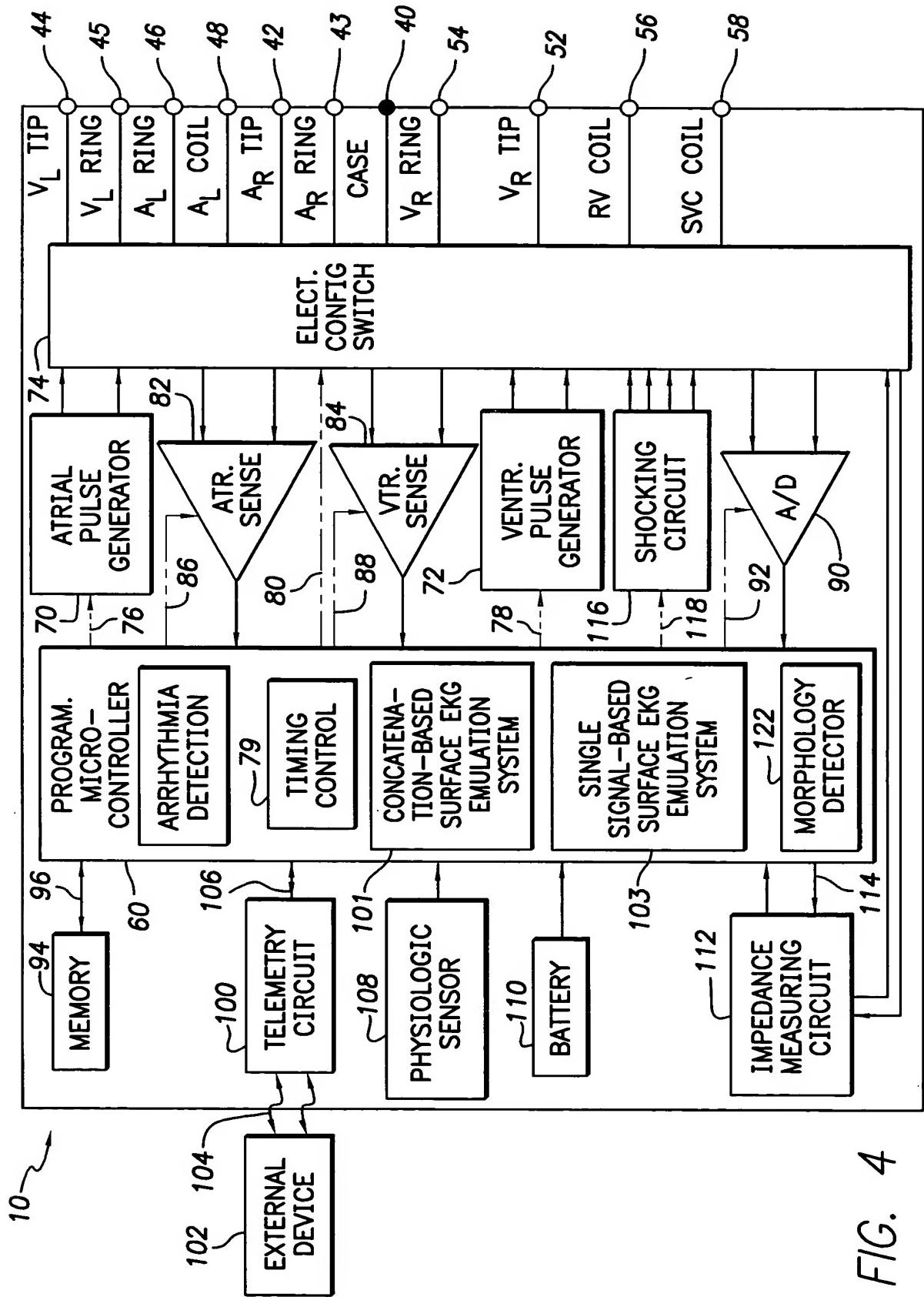

FIG. 4

FIG. 5

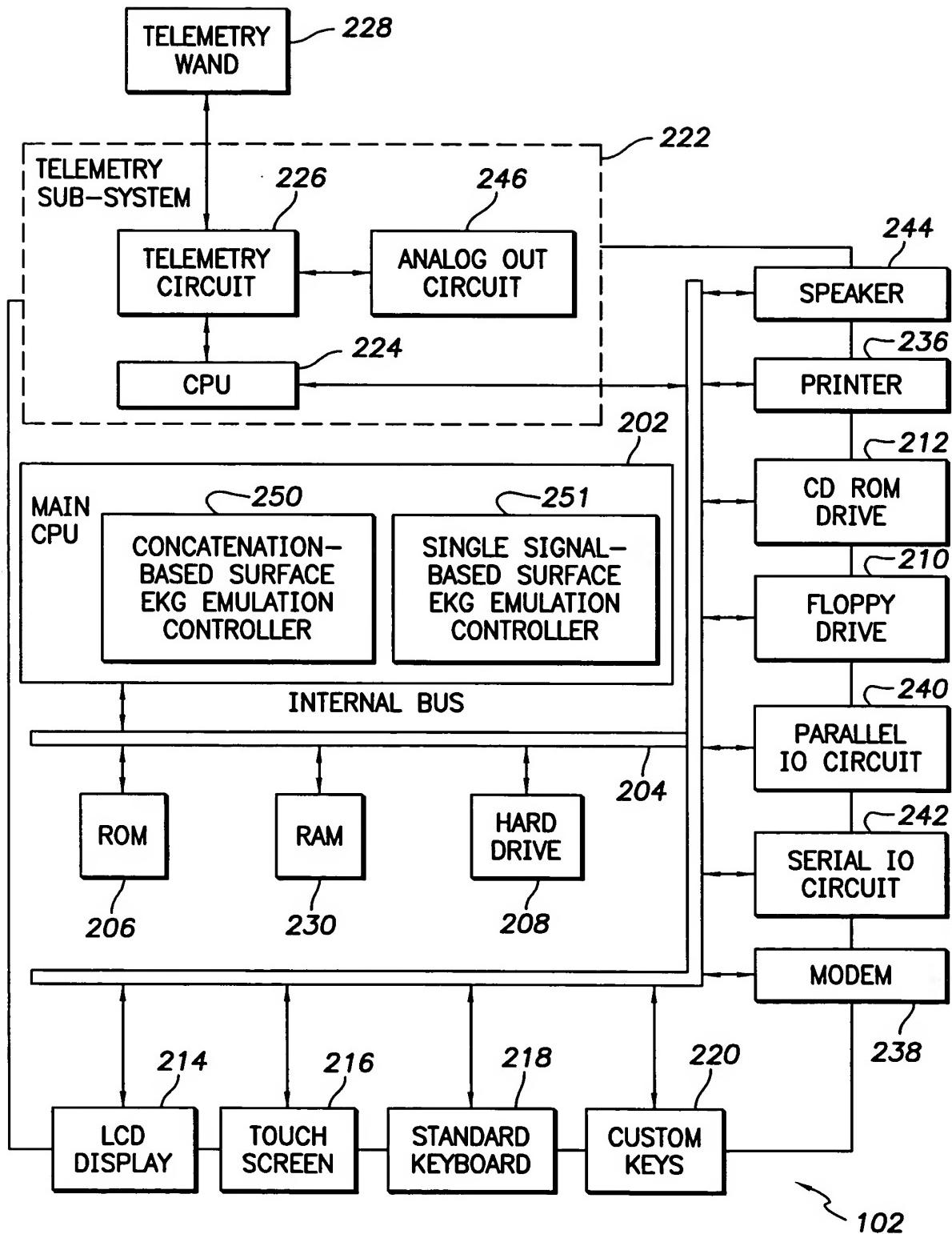

FIG. 6

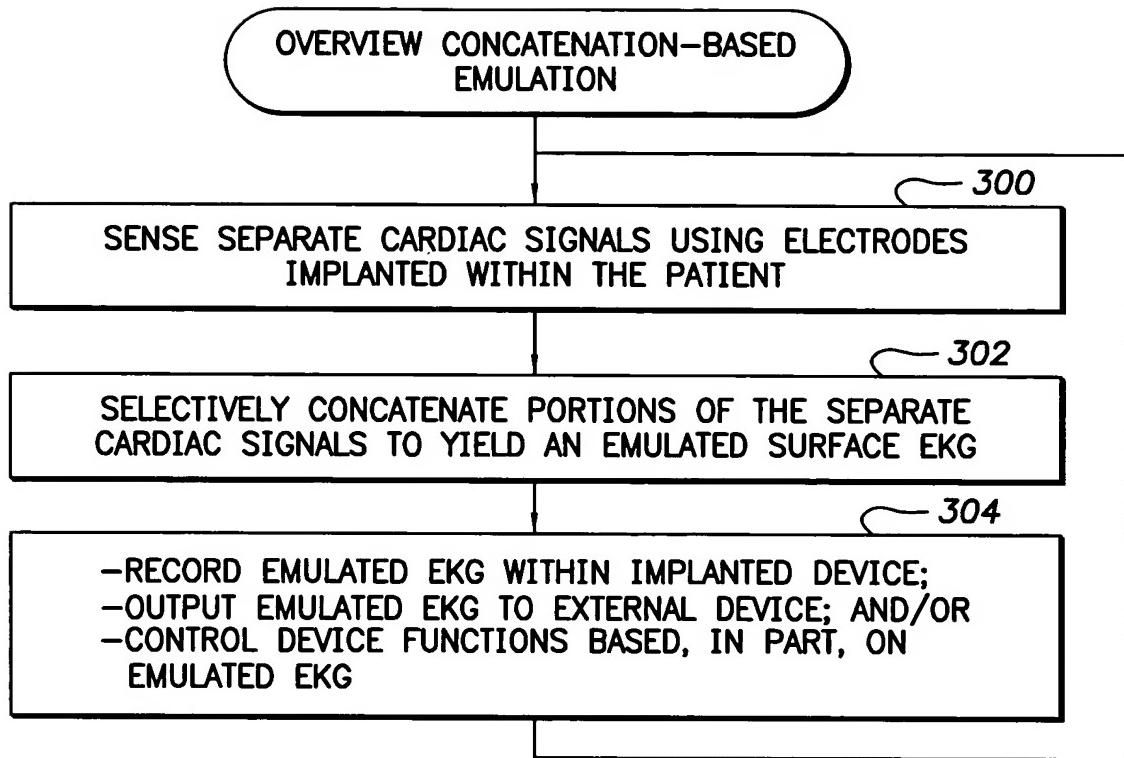

FIG. 7

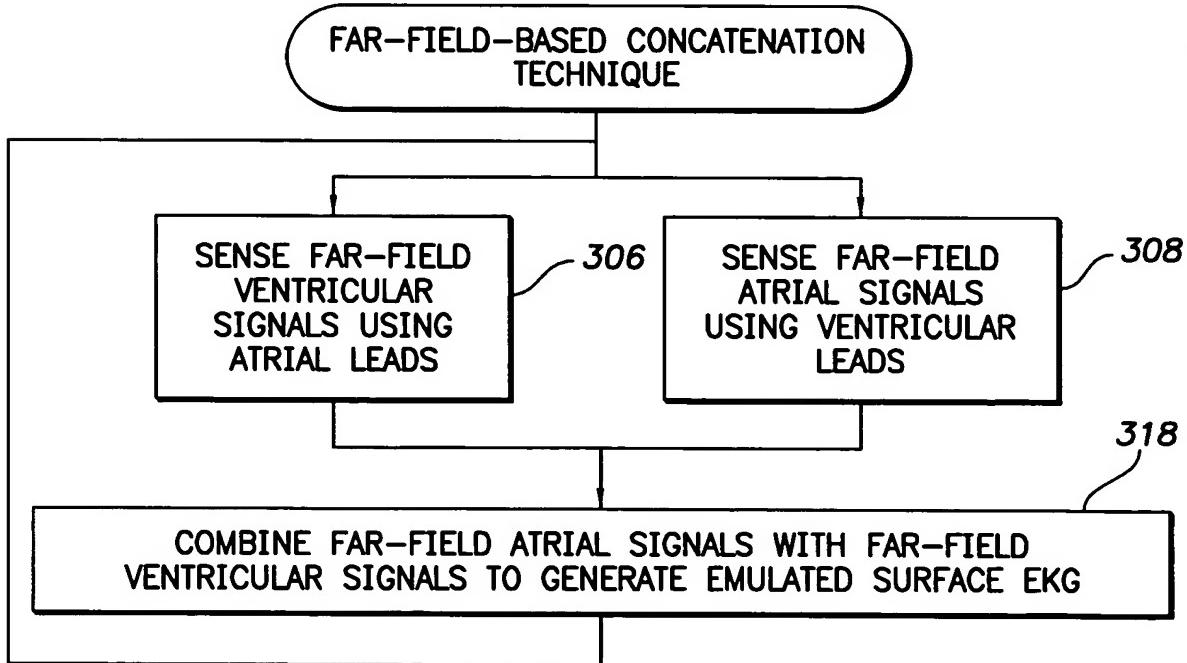

FIG. 8

FAR FIELD SENSING OF R AND T FROM ATRIAL CHANNEL

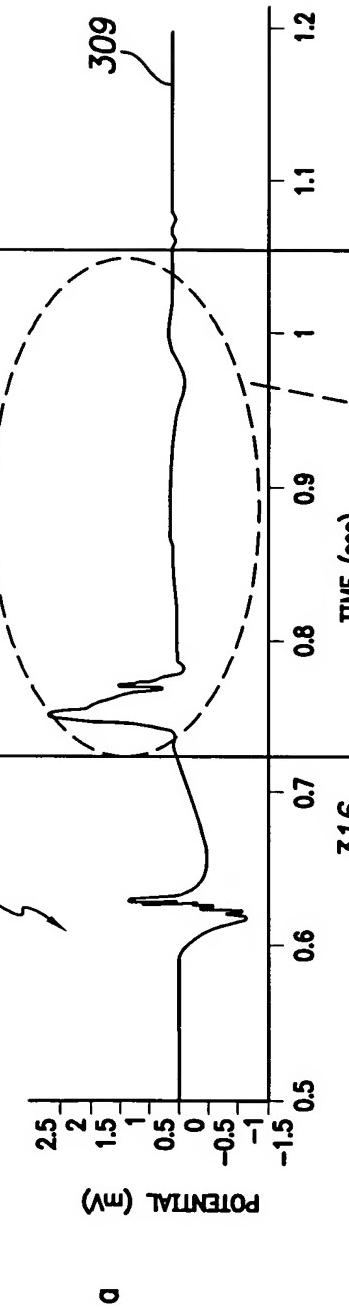

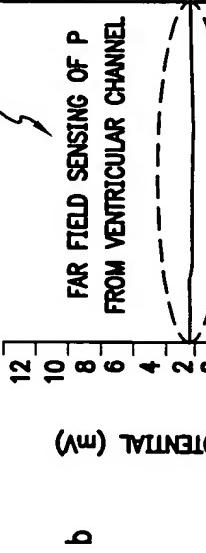

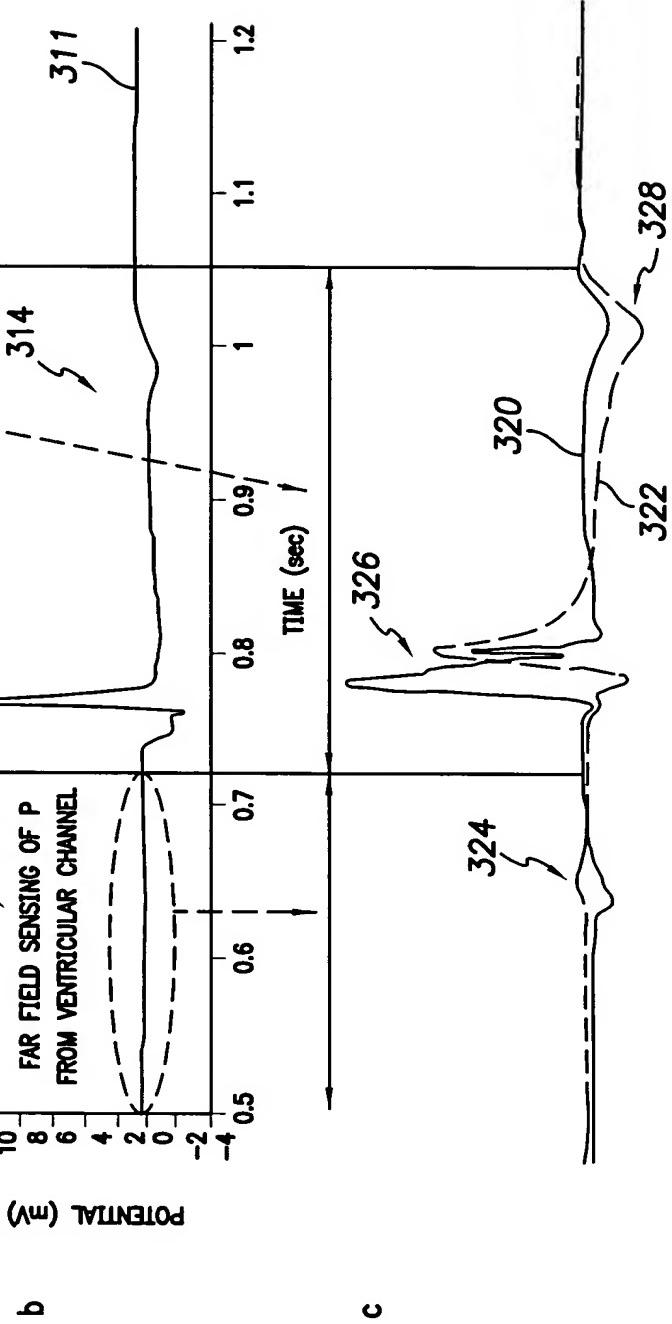

FIG. 9

7/20



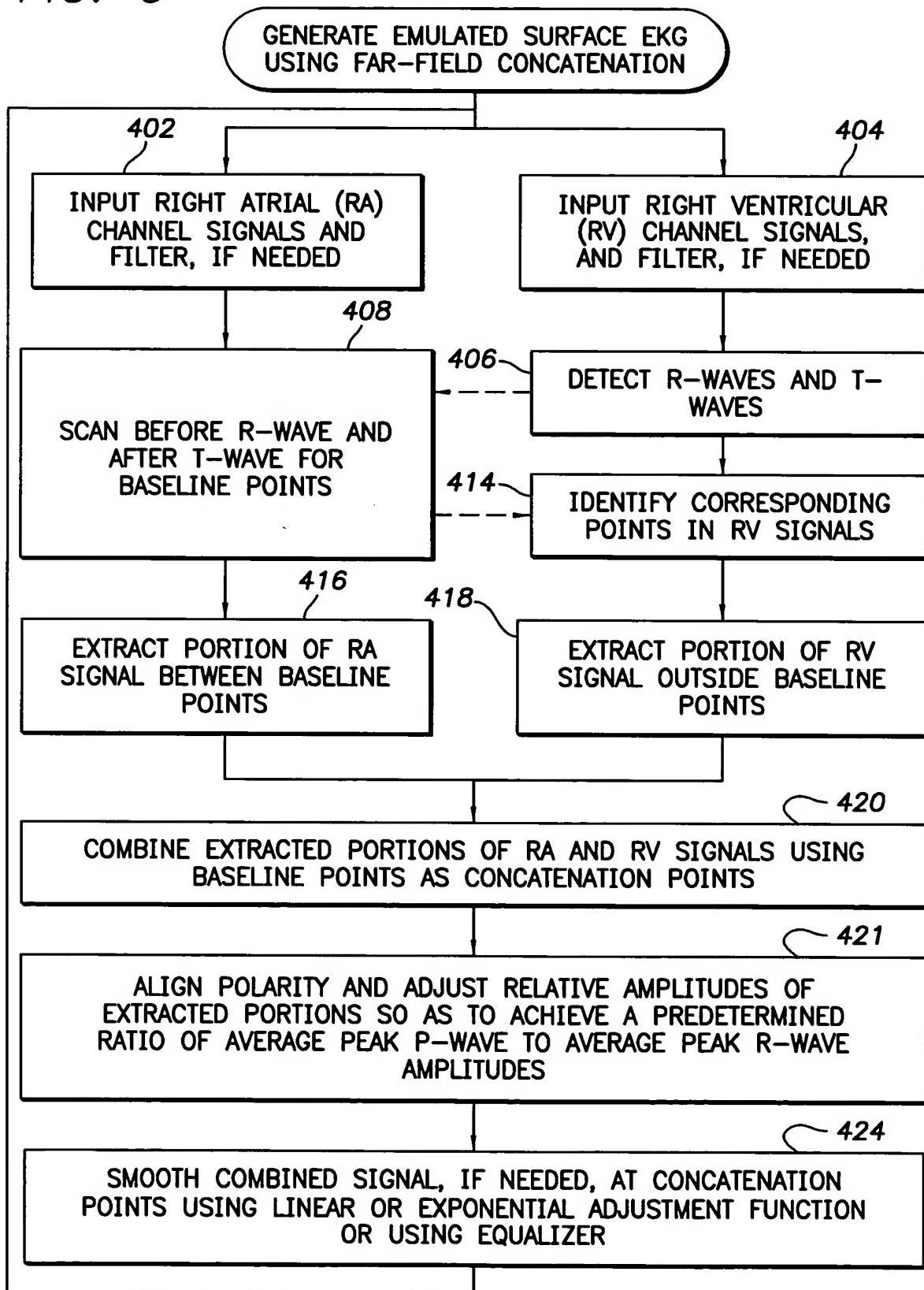

8/20

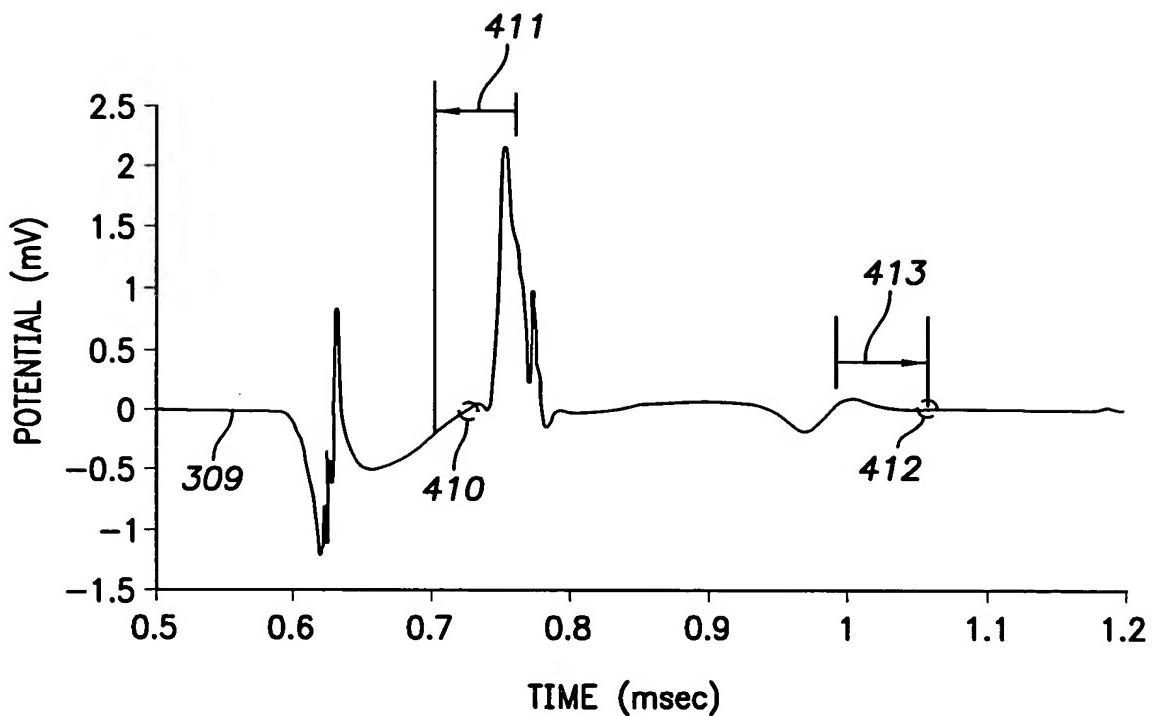

FIG. 10

FIG. 11

9/20

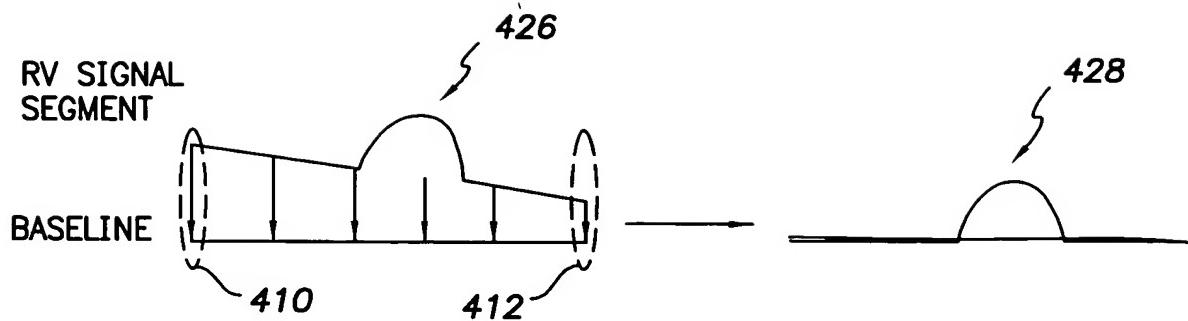

FIG. 12

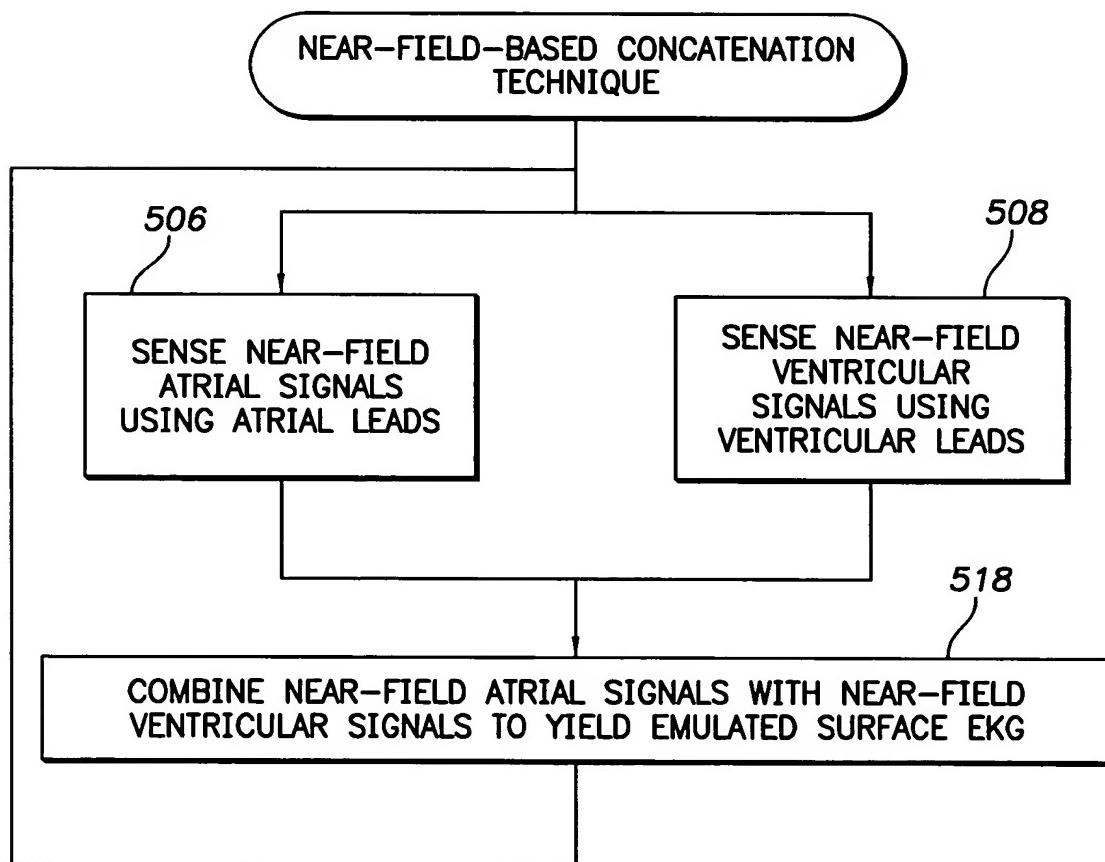

FIG. 13

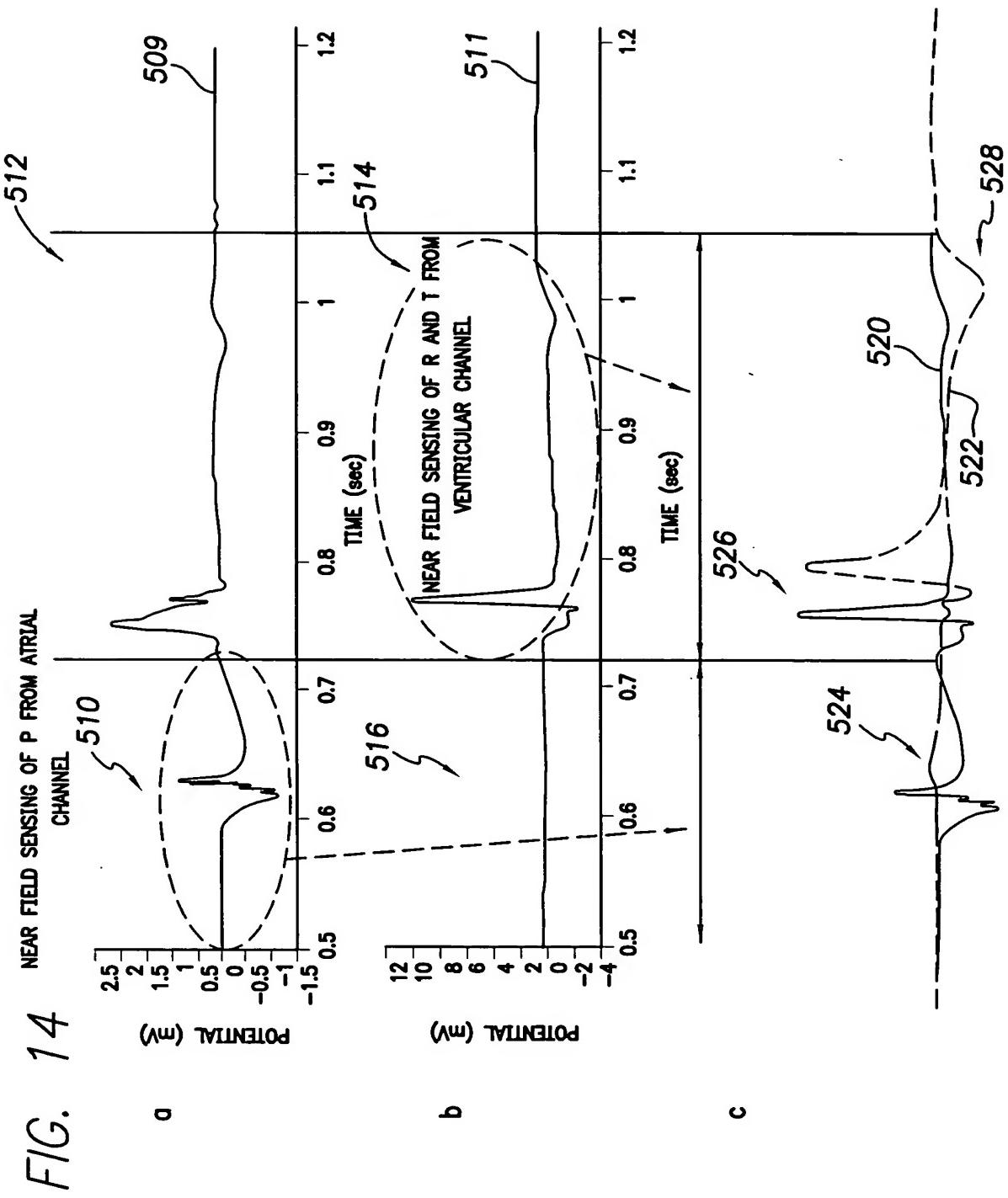

FIG. 15



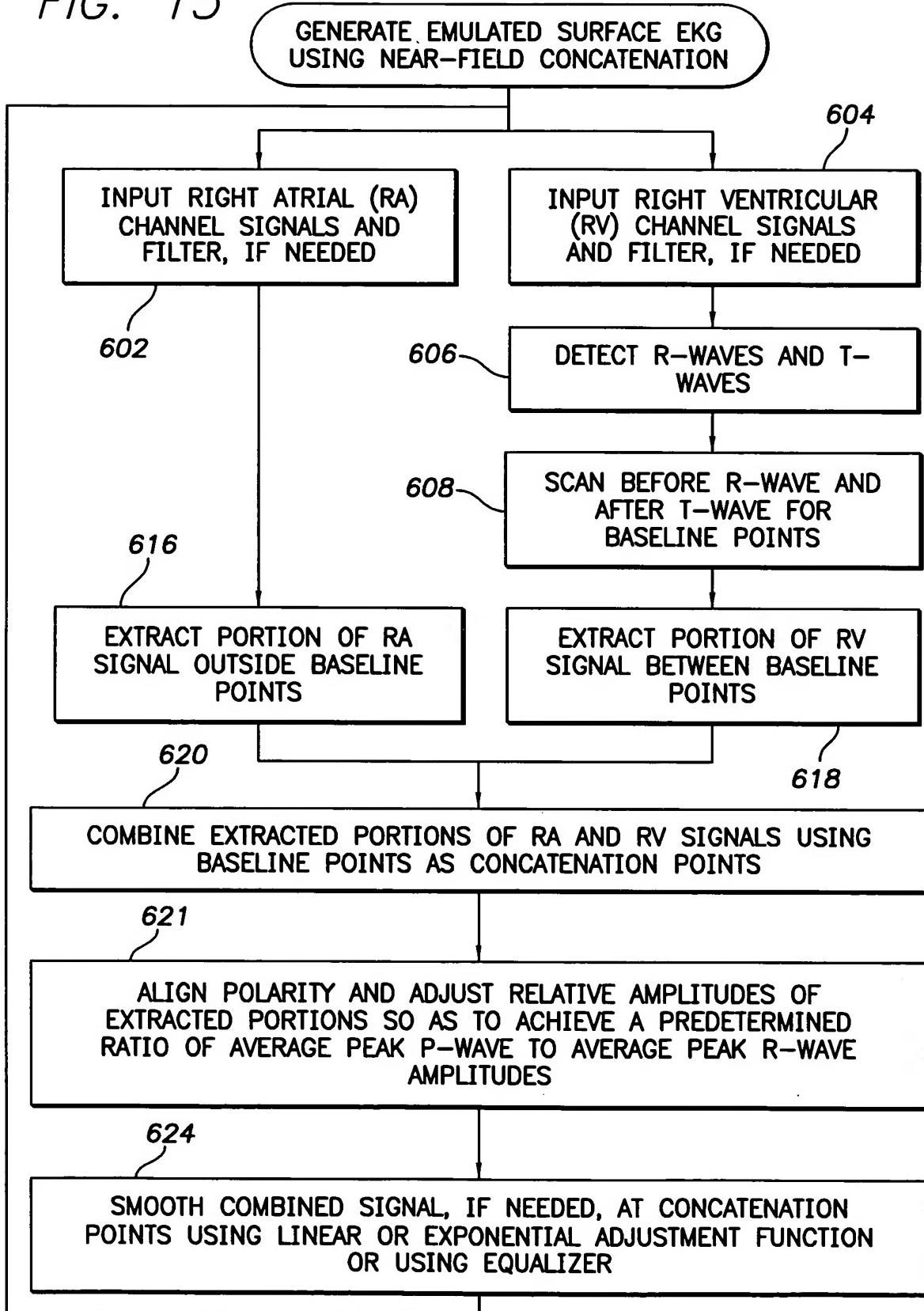

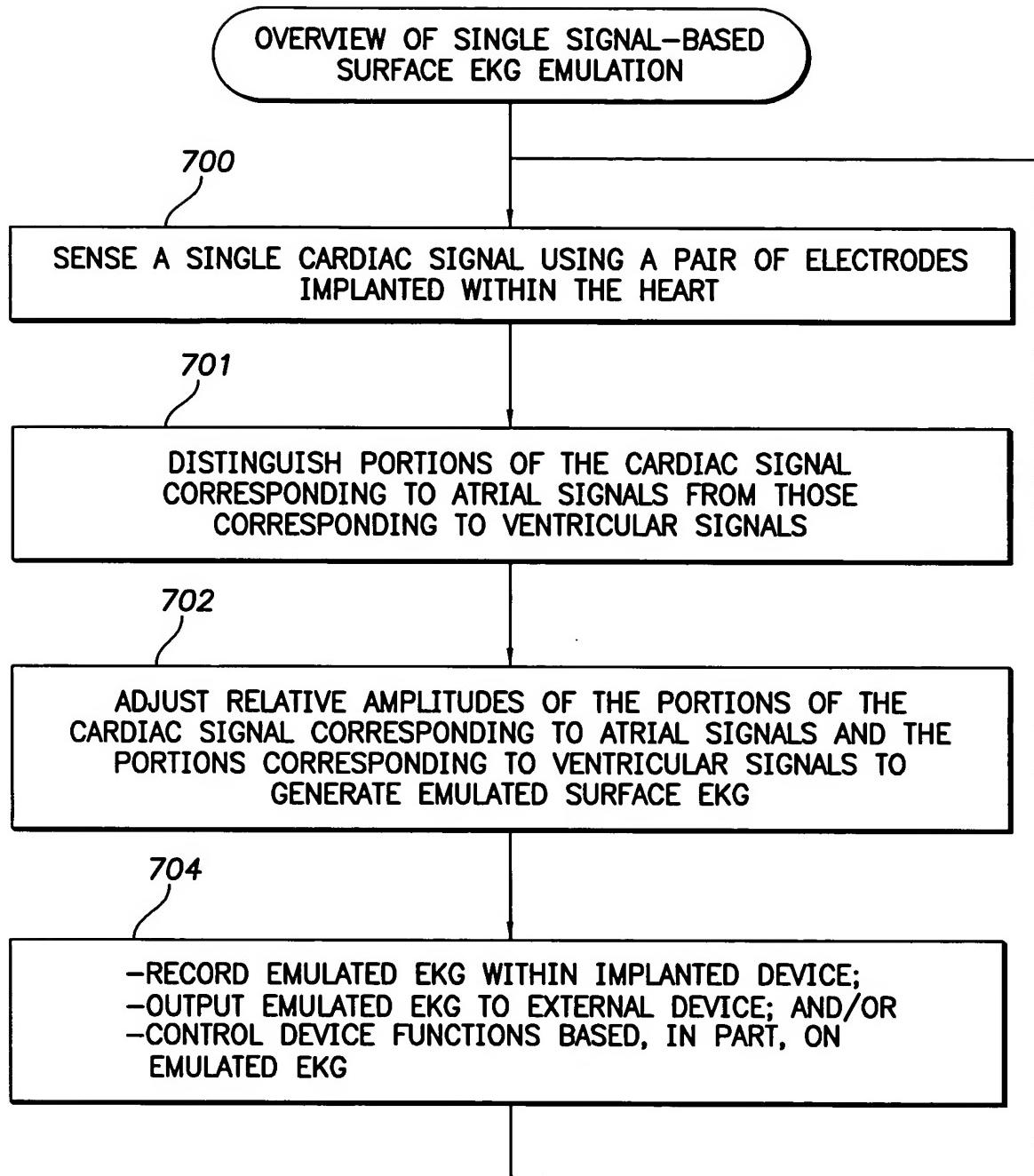

FIG. 16

13/20

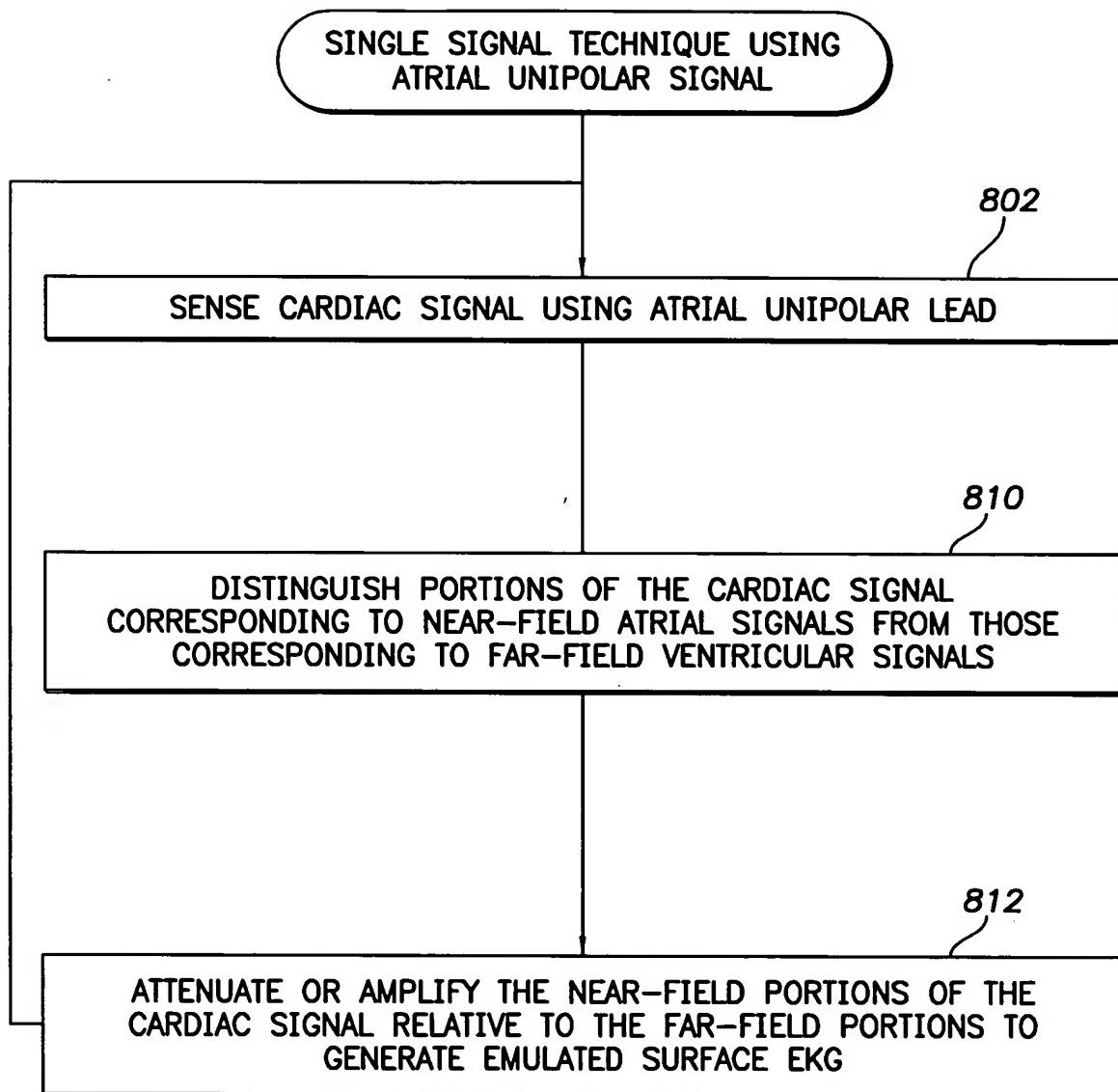

FIG. 17

FIG. 18



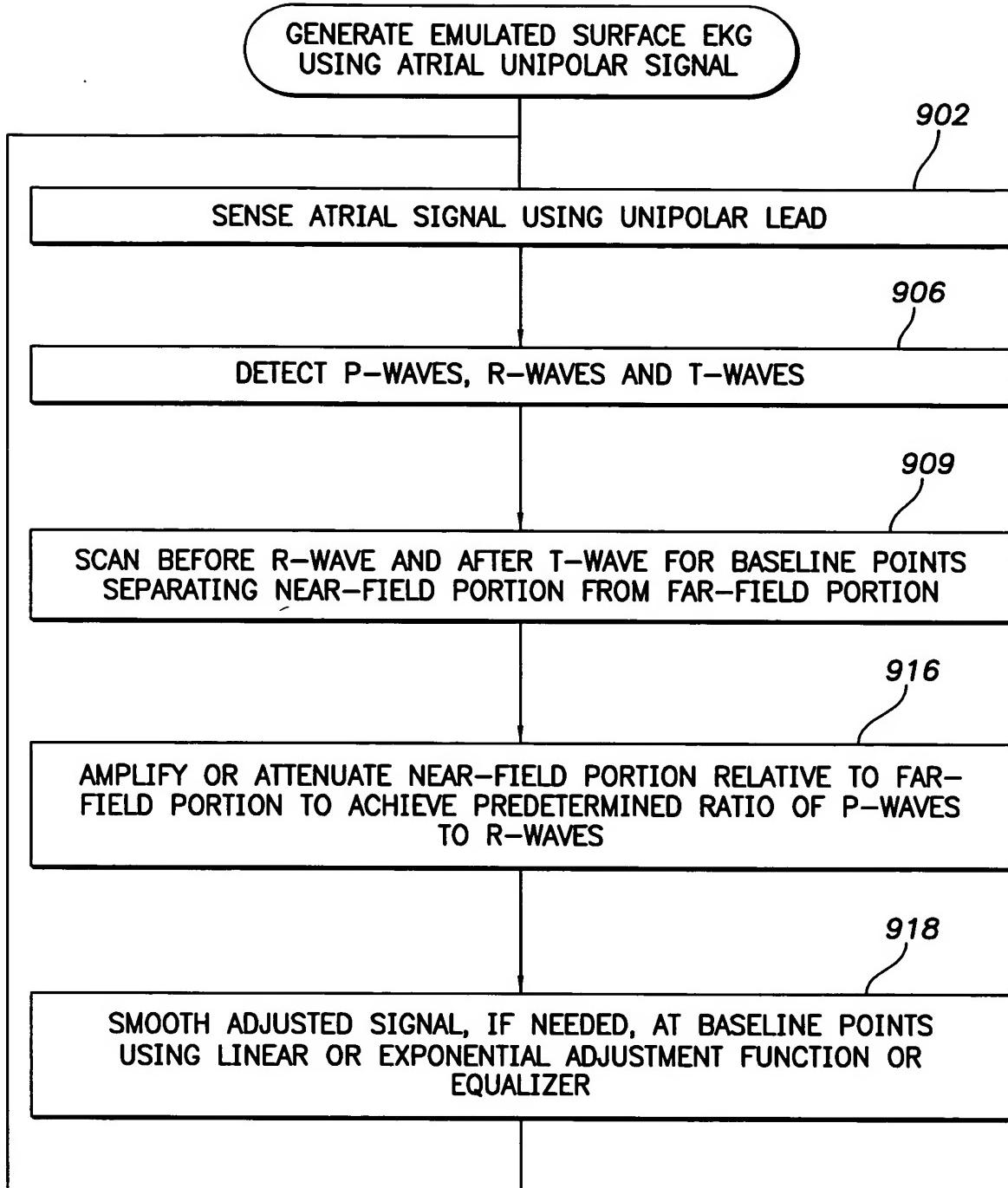

FIG. 19

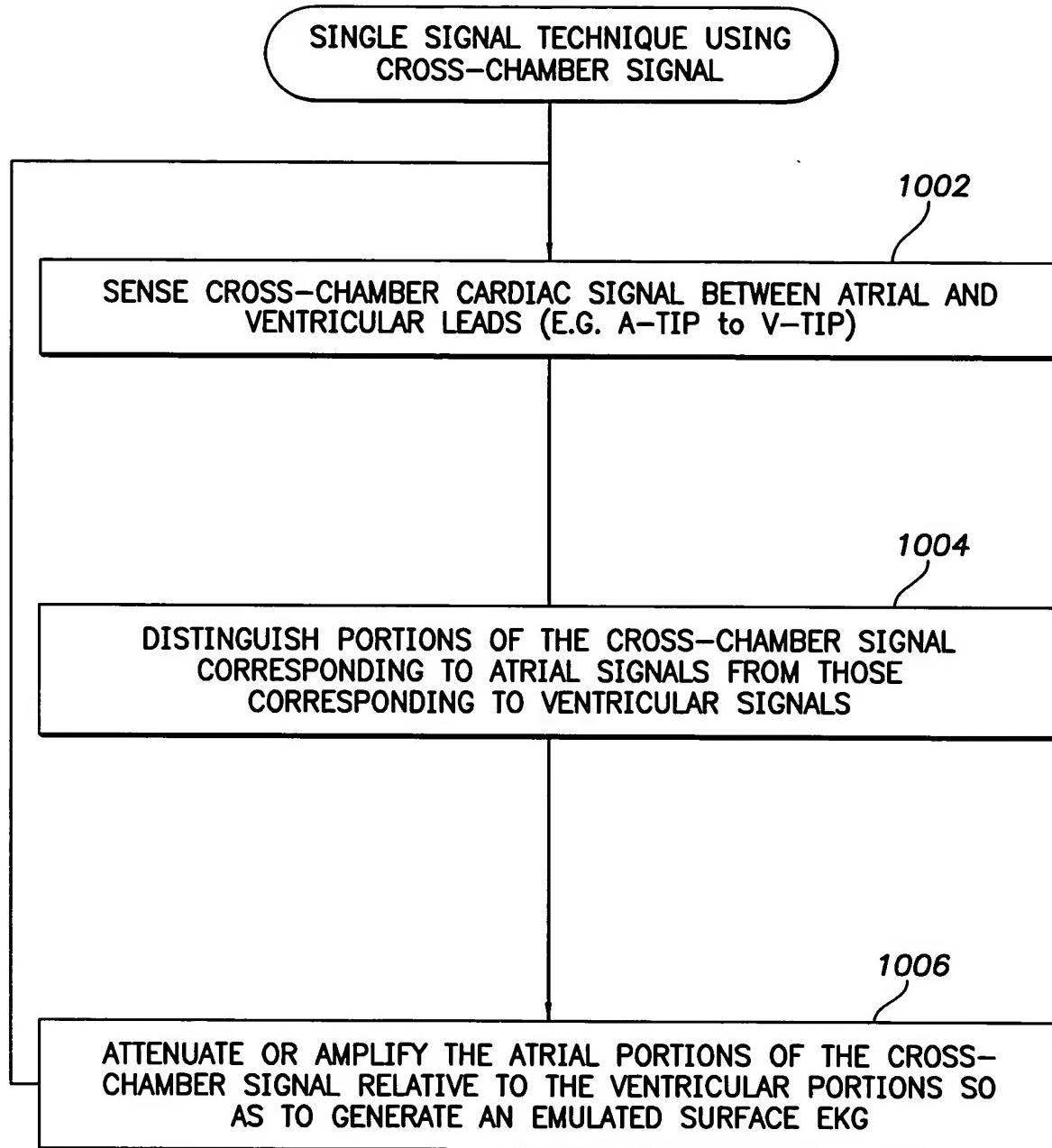

FIG. 20

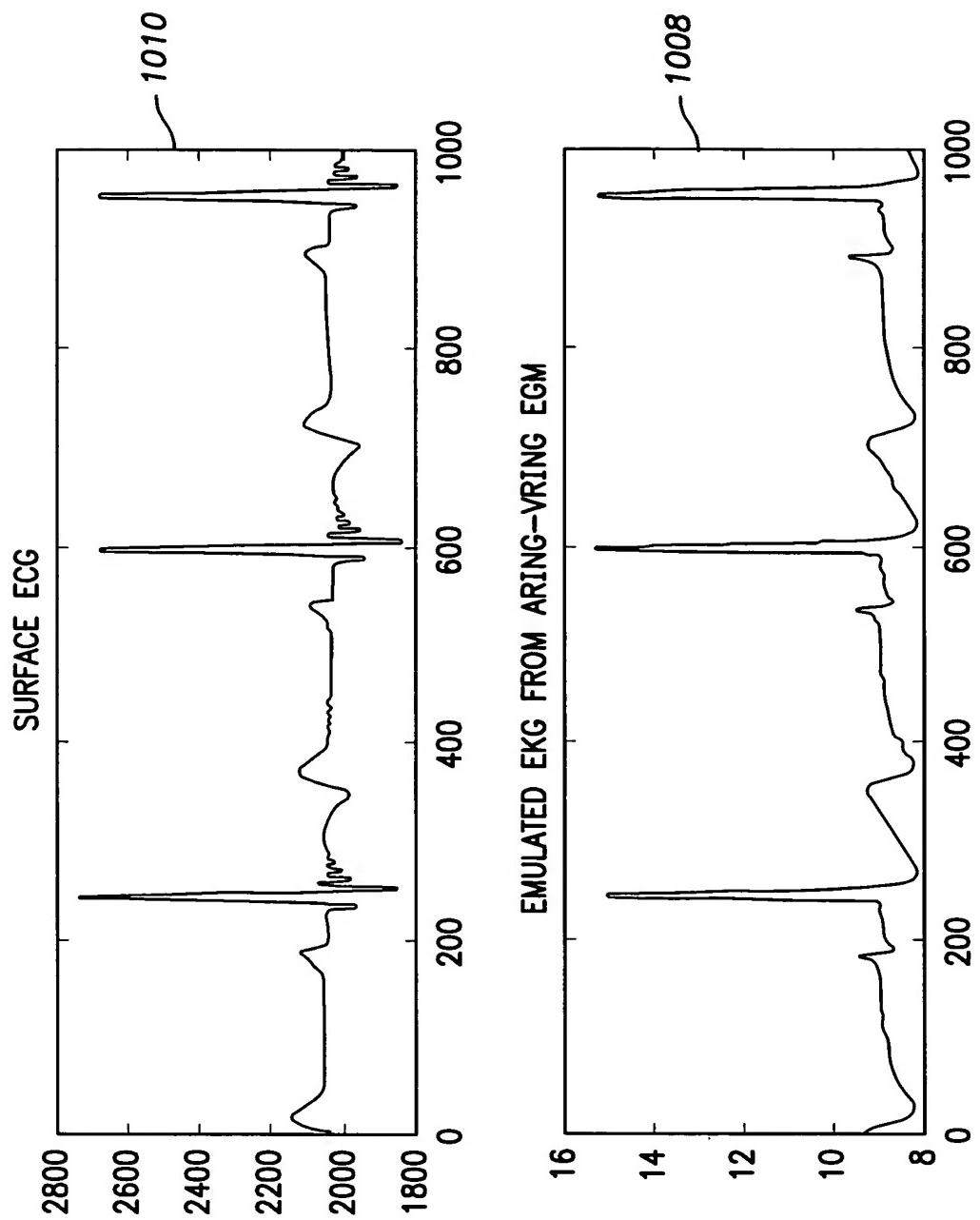

FIG. 21

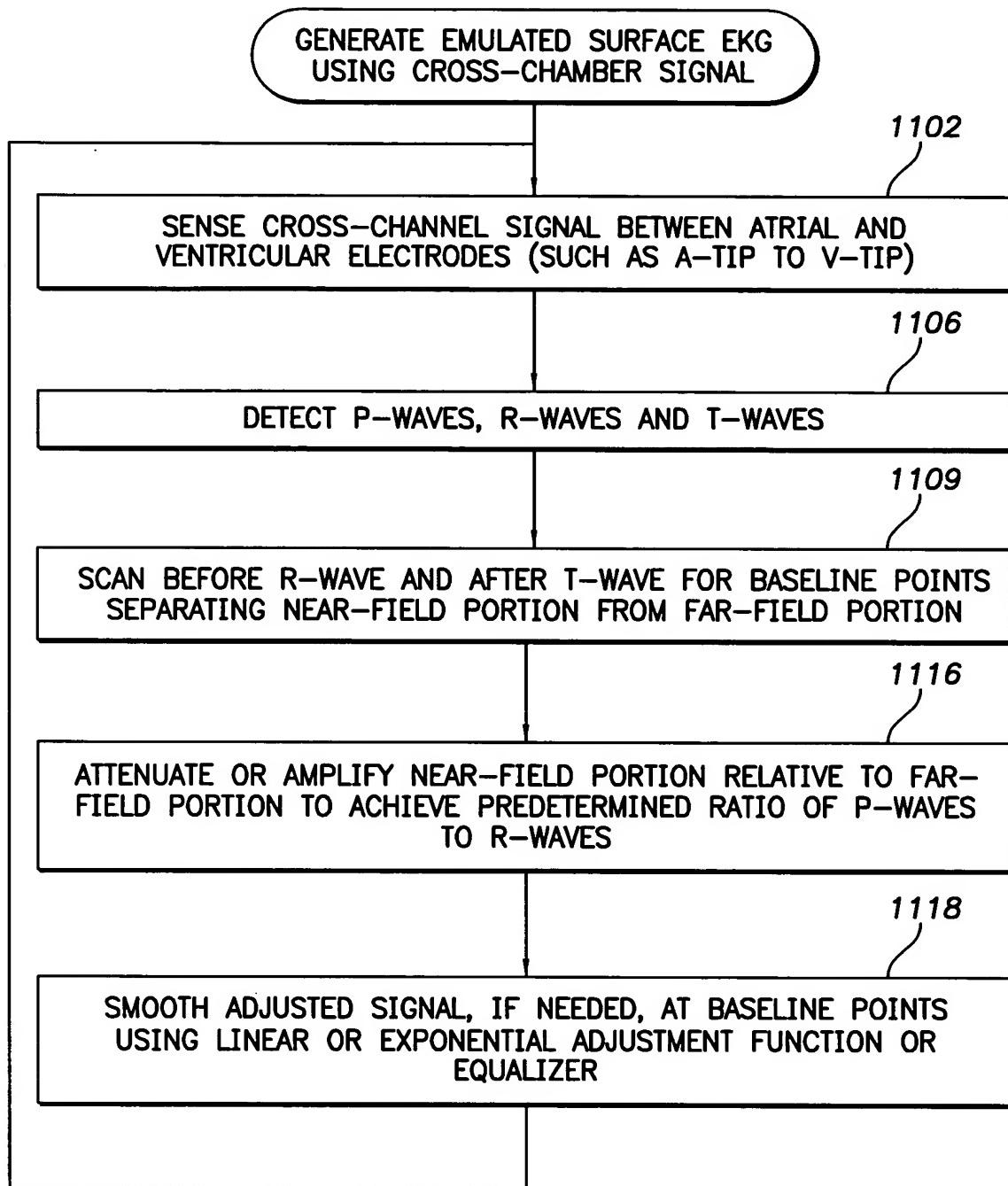

FIG. 22

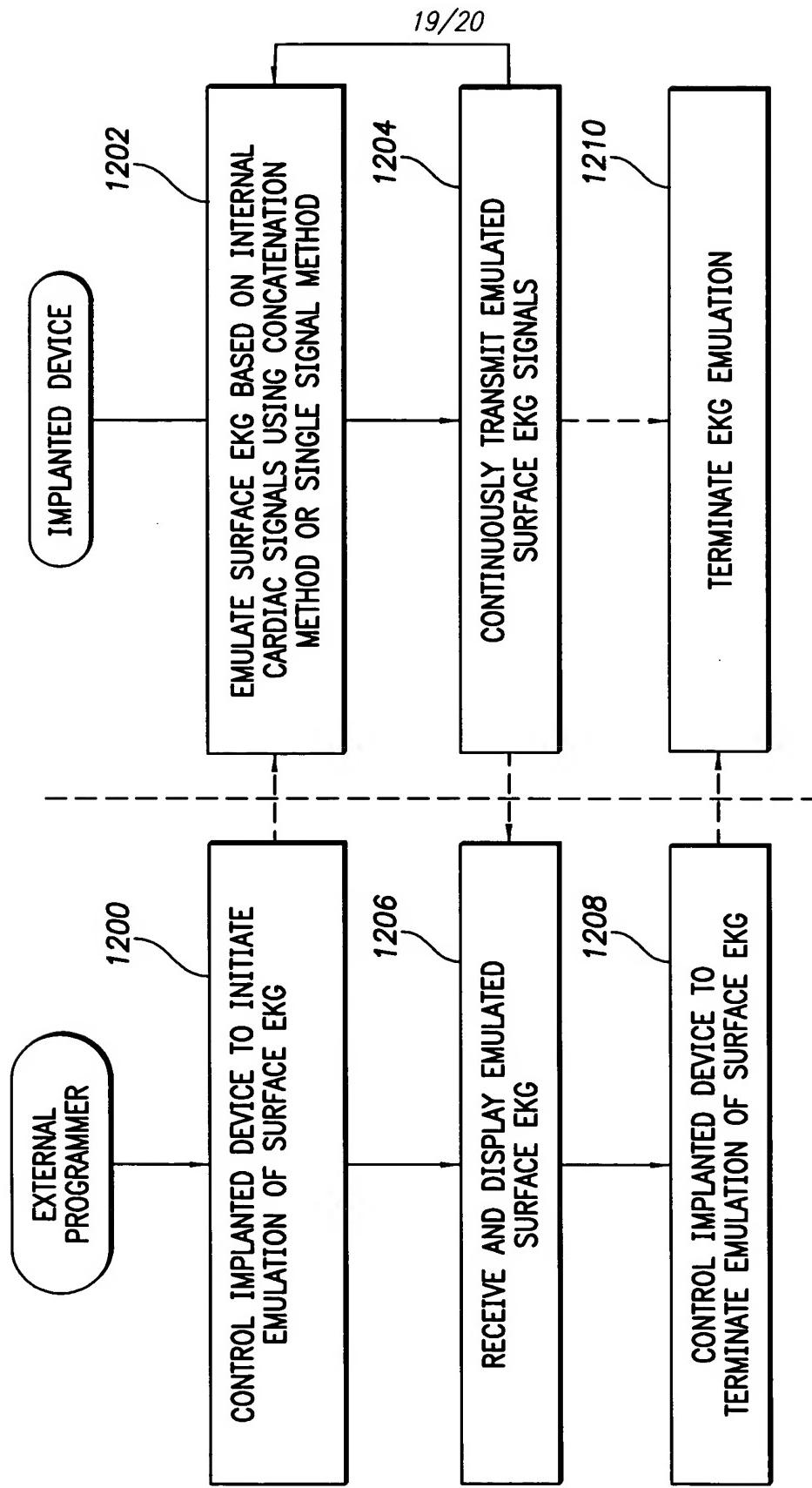

FIG. 23

FIG. 24

